

A Novel Approach to Obtaining Tissue in a Difficult to Access Indeterminate Biliary Stricture: Percutaneous Cholangioscopy and Biopsy Abigail Schubach, MS, MD, Amulya Penmetsa MD, Ashwani Sharma, MD, Shivangi Kothari, MD

University of Rochester Medical Center, Rochester NY



Introduction:

- The treatment of benign etiologies of biliary strictures, such as chronic pancreatitis, primary sclerosing cholangitis and choledocholithiasis, differ greatly from the treatment of malignant strictures, which often require surgical intervention.
- The first line tissue acquisition technique from biliary strictures with ERCP with brushings has suffered from low sensitivity and poor negative predictive value, estimated to be 41.6% and 58%, respectively¹.
- Furthermore, tortuous or narrowed duodenal or biliary anatomy, often seen in patients with carcinoma, can also present obstacles.
- We present a case of percutaneous transhepatic cholangioscopy (PTCS) using the Spyglass (SG) DS cholangioscope, resulting in a definitive diagnosis of a cholangiocarcinoma after previous failed attempts by several standard methods.

Case Description:

- A 59 year old female presented with one week of epigastric pain, jaundice and pruritus. Alkaline phosphatase, direct bilirubin and CA 19 9 were elevated.
- Magnetic resonance imaging (MRI) showed intrahepatic biliary ductal dilation with cutoff near the hepatic hilum, concerning for cholangiocarcinoma (Fig. A).

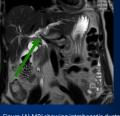

Figure (A) MRI showing intrahepatic ductal dilation with cutoff at the hilum and prominent perihilar soft tissue.

Case Description Continued;

- Endoscopic retrograde cholangiopancreatography (ERCP) showed luminal narrowing in the duodenal sweep with edema and ulcerations, and biopsies from the duodenal stricture showed small bowel inflammation (Fig. B).
- Interventional radiology (IR) performed direct biliary duct biopsy that showed atypical epithelial cells.
- Endoscopic ultrasound (EUS) with fine needle aspiration (FNA) of a hypoechoic soft tissue area in the gallbladder neck showed acute inflammation (Fig. C).
- To ultimately reach a diagnosis, percutaneous access was obtained by interventional radiology, and a SG cholangioscope was advanced through the IR catheter sheath across the common hepatic duct to obtain targeted biopsies, which were positive for adenocarcinoma (Fig. D). The patient was then started on chemotherapy.

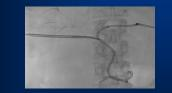

Figure (D) Spyglass cholangioscope advancing through PTC to obtain biopsies.

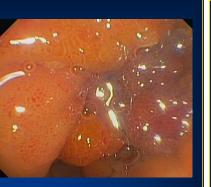

Figure (B) Fixed luminal narrowing in the duodenal sweep due to mucosal nodularity, edema, friable mucosa and ulcerations.

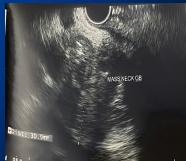

Figure (C) EUS demonstrating luminal narrowing in duodenal sweep, hypoechoic soft tissue area in gallbladder neck with drains traversing area.

Conclusions:

- Here, we present a successful biopsy of mild to poorly differentiated adenocarcinoma of the bile duct using Spyglass through a percutaneous approach.
- The success rate of PTCS assisted biopsy reported in the literature has been 100%, though with extremely limited data^{2,3,4}.
- Traditionally, PTCS has been the answer for biopsies unable to be obtained with the modalities like ERCP and EUS. PTCS unfortunately requires large tract dilation and days of sinus tract maturation to allow for a scope passage.
- SG assisted PTCS has been reported to have a smaller dilation requirement and less adverse events when compared to traditional PCTS. However, reports of SG with a transcutaneous approach are extremely limited 56
- Our case highlights a multi disciplinary approach with SG assisted PTCS in diagnosing malignancy when standard methods were unsuccessful.
- With the need for a safe, effective, and painless method to biopsy biliary strictures and treat biliary stones in patients where ERCP and EUS/FNA are not achievable, we believe SG assisted percutaneous cholangioscopy is positioned to be a potential answer.

Reference

- L Bune A S T Cave and R. Checkin (2013). Sens v yo endoscopic etrog ade cholang opunc ealography sandard cyology 10 yeve of the enzure Supplicity. 304 311. Of H E 2016 Percuranceur standpal Cholang oscopy in Bioen e c Anas emos S T c u e. C n Endosc 49(6) 530 532.
- Hwang Win K, C. Li BL, H. Mo, L. Yang Y, H. Hoh M, Y Halinds, K. Huen 1995. He cultabeut the doctrobuctopic to all y all conselemble experience. Hol Sconsocu verse in site Takito (1) [34:190.
 Ponchan T, G Genn A, M. Ote, L. Hen y M, Mo y B both and P. Vert e 1996. Methods, indication, and exus so perculations chiededhordscopy Asset os a Statistication su gety 223 [23:56.
- cho ang oscopy sys em SpyG ass in billany disease a single cen e prospect ve coho s udy and agg ega ed ev ew." Su g Endosc 31(5) 2223 22: Si Z 2021 Value o SpyG ass sing e opera or cho edochoscopy sys em n he d'agnos s'and ea men o pa en sw h b a y rac d'seases